



Neutropenia Due to Very Long Time Propylthiouracil Usage in Toxic Multinodular Goiter

Toksik Multinodüler Guatrda Çok Uzun Süreli Propiltiourasil Kullanımına Bağlı Nötropeni

Elif Turan, Ahmet Kaya*, Mustafa Kulaksızoğlu*, Bahar Kandemir**, İbrahim Erayman**

Bozok University Faculty of Medicine, Department of Endocrinology and Metabolic Disease, Yozgat, Turkey

*Necmettin Erbakan University Faculty of Medicine, Department of Endocrinology and Metabolic Disease, Konya, Turkey

**Necmettin Erbakan University Faculty of Medicine, Department of Infection Disease, Konya, Turkey

Abstract

Thyrotoxicosis affects hematopoiesis in several ways and thioamides may cause myelosuppression. We report a case of febrile neutropenia in a patient with hyperthyroidism who was using propylthiouracil for nearly 20 years for the treatment of toxic multinodular goitre. After surgery, the patient was euthyroid and neutropenia resolved. Postoperative pathology was evaluated as micropapillary thyroid carcinoma.

Keywords: Thyrotoxicosis, neutropenia, propylthiouracil

Öz

Tirotoksikoz çeşitli yollarla hemtopoezi etkiler ve tionamidlerle birlikte miyelosupresyona neden olabilir. Toksik multinodüler guatra bağlı 20 yıl gibi uzun bir süre propiltiourasil kullanan ve febril nötropeni nedeniyle hastaneye yatırılıp yapılan hipertiroidili bir hasta sunduk. Total tiroidektomi olduktan sonra hasta ötiroid iken nötropenisi düzeldi. Postoperatif patoloji ise mikropapiller tiroid karsinomu olarak değerlendirildi.

Anahtar kelimeler: Tirotoksikoz, nötropeni, propiltiourasil

Introduction

It is well known that hyperthyroidism itself and thioamides both cause myelosuppression (1,2). While thionamides are responsible for most cases of the myelosuppression, some studies have suggested that toxic factors involving some essential metabolic pathways might be an underlying cause; thyrotoxicosis itself can also lead to myelosuppression because of immune mechanisms mediating the occurrence of granulocytopenia (3). We report a case of hyperthyroidism due to toxic multinodular goiter, nearly 20 years of propylthiouracil usage, severe neutropenia requiring hospitalization, and reversing after surgery.

Case Report

A 48-year-old female patient was admitted to the endocrinology outpatient clinic with the complaints of generalized fatigue, ulcers in the mouth, nausea, vomiting, shivering, and fever two years ago. She was taking propylthiouracil for the last 18 years at intervals because of neutropenia. Since she was living in a rural area, routine follow-up could not be done. On physical examination, her blood pressure was 100/60 mm/Hg, heart rate was 92 bpm, and body temperature was

37.7 °C. She had multiple small ulcers on oral mucosa and bilateral multiple nodules detected on thyroid examination. Laboratory parameters were: free thyroxine (fT₄): 2.14 ng/dl (0.61-1.12) free triiodotironin (fT₃): 5.71 pg/ml (2.0-4.4), thyroid stimulating hormone (TSH): 0.02 µIU/ml (0.34-5.6); anti-thyroglobulin antibody and anti-microsomal antibodies: negative, leukocytes: 0.82x10³ K/uL and neutrophil: 200 /mm³. Peripheral blood smear was consistent with neutrophils. The trachea was deviated to the right side and she had pneumonic infiltrate in the left lower lobe on chest x-ray (Figure 1). Thyroid ultrasound demonstrated multiple nodules bilaterally and the largest one in the left lobe measuring 38x22 mm was isoechoic. Thyroid scintigraphy showed multiple hyperactive and hypoactive nodules (Figure 2). The patient was referred to the hematology department. Bone marrow biopsy revealed normocellular bone marrow. Propylthiouracil was discontinued at admission. Imipenem+cilastatin sodium and teicoplanin therapy was initiated. During treatment, nodular opacity and ground glass appearance was seen in the laterobasilar segment of the left lobe on thoracic computed tomography (CT). Eight days after imipenem+cilastatin sodium and teicoplanin, amphotericin-B was added to the regimen due to high fever and negative cultures. Control leukocytes ranged

between 2.5 and 3.5×10^3 K/uL. One month after discharge, leukocyte count was 5.2×10^3 K/uL, neutrophil count was $2560/\text{mm}^3$, fT_3 and fT_4 levels were elevated [fT_3 : 13.1 pg/ml (2.5 - 3.9), fT_4 : 2.90 ng/dl (0.61 - 1.12)], TSH level was 0.02 $\mu\text{U}/\text{ml}$ (0.34 - 5.6), thus, methimazole was started. After three days, she had fever (38.3 °C) and leukocyte count dropped to 0.60×10^3 K/uL. Methimazole was stopped and she was started imipenem+cilastatin sodium and granulocyte colony-stimulating factor (G-CSF). Neutrophil count rose to $2560/\text{mm}^3$. She had never achieved euthyroidism thereafter and thyroidectomy was planned urgently. Potassium iodide solution 2x5 drops, prednisolone 60 mg/day and propranolol 3x20 mg were started. Before the operation, her laboratory results showed that she was euthyroid. Total thyroidectomy was performed. Histological examination revealed that the nodule examined in the left lobe was benign, but a papillary micro-carcinoma follicular variant was present in the right lobe (diameter=0.7 cm). She achieved euthyroidism in the follow-up with L-thyroxine and leukocyte count did not drop after thyroidectomy (Table 1).

Discussion

Thyrotoxicosis affects hematopoiesis in several ways, although clinically important abnormalities are rare. In the literature, there are a few case reports on hyperthyroidism associated with pancytopenia (4,5). Although the mechanism of pancytopenia in patients with hyperthyroidism is unclear, this may be related to the reduced life span of whole blood components partially due to the autoimmune mechanism or disturbances in the maturation and differentiation of the pluripotent stem cells. In this case, a bone marrow biopsy, which has showed normocellular marrow and no signs of atypia, was done. Granulopoiesis slows down and neutrophil survival is decreased in hyperthyroidism, additionally, in autoimmune thyroid disorders, antineutrophilic antibodies may develop which can all be responsible for cytopenia (3). Propylthiouracil and methimazole are the most commonly used agents in the medical treatment of hyperthyroidism. Transaminase elevation and skin reactions can be seen during treatment.



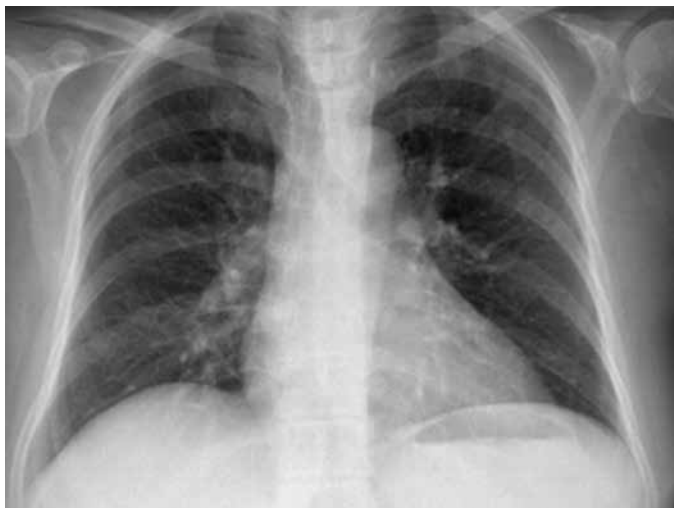

Figure 1. Chest x-ray showed trachea deviation to right and pneumonic infiltration in left inferior lobe

Agranulocytosis is the most serious and feared complication of the medical therapy which might be seen in the first three months of treatment (6,7). 0.1-1% of patients treated with propylthiouracil have the risk of developing severe neutropenia (<500), while the majority may develop mild neutropenia (<1500) (8). Patients taking these treatments should be informed about symptoms of neutropenia, and regular complete blood count should be done (9). Leukocyte count is the simplest and accurate way of diagnosing agranulocytosis (10). G-CSF shortens the time of agranulocytosis. Minimum time to recovery from neutropenia after cessation of drug usage is five days, but mostly it takes one or two weeks (11,12,13). In our case, neutropenia recovered after G-CSF treatment, but neutrophil count did not rise up to $1500/\text{mm}^3$. In this case, neutropenia worsened after thionomide usage but did not return to the normal for months, which can be explained by the disease nature that thyrotoxicosis itself can make agranulocytosis. After surgical removal of the thyroid gland, leukocyte and neutrophil counts were within the normal range. Neutrophil counts did not rise to the normal range after cessation of anti-thyroid drugs and remained in the lower limits (average 2.5 - 3.5×10^3 K/uL) during follow-up after thyroidectomy. The level of white blood cells was found to be normal only once (5.2×10^3 K/uL) during the follow-up of 4 months that the patient was unmedicated. We thought that if we treat thyrotoxicosis, neutropenia might improve. Thus, we planned to switch from propylthiouracil to methimazole to keep the patient stable for surgery. Three therapeutic options are available for toxic nodules: surgery, ^{131}I therapy and ethanol injection. Anti-thyroid drugs can be used prior to definitive therapy if necessary, for example during pregnancy (14). This patient was followed by different clinics for several years, however, she has not attended regular follow-up visits in any of these clinics. Therefore, anti-thyroid therapy has continued without a long-term treatment plan. Radioiodine is a very effective therapy and over 25 years ago it had long term experiences. It can be chosen in most patients particularly in older patients. Because it's easy and convenience slightly lower expense, avoiding from a scar, and avoiding from hospitalization (15).

Surgery is indicated for large nodules, especially when they have a large cystic component, in young patients. It consists of a total lobectomy and must be performed after restoration of an euthyroid by anti-thyroid drugs. After surgery, late hypothyroidism

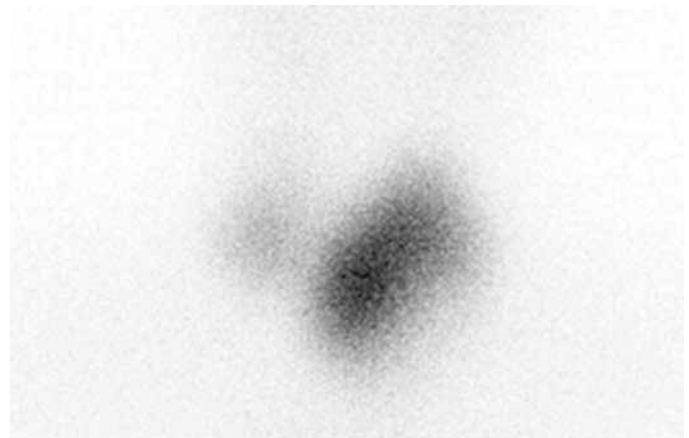

Figure 2. Thyroid scintigraphy showed multiple hyperactive and hypoactive nodules

Date	TSH (Miu/ML) (0.35-5.4)	ft ₄ (ng/dl) (0.61-1.12)	ft ₃ (pg/ml) (2.5-3.9)	WBC (K/UL) (4-10)	NEU (K/UL) (1.5-7.3)	TGAb (IU/ml) (0-9)	TMAB (IU/ml) (0-40)
1. day	<0.004	3.59	10.8	3.2	1.1		
30. day	0.02	2.14	5.71	0.82	0.02		
34. day				1.77	0.49		
38. day				3.74	2.51		
46. day				2.98	1.76		
48. day	0.06	1.89	6.86	2.92	1.80		
54. day	0.02	1.49	10.26	2.18	1.06	4.0	0.7
60. day				2.69	1.35		
81. day	0.02	2.42	13.61	2.45	0.91		
105. day				5.27	2.56		
132. day	0.02	2.90	13.12	2.94	1.56		
142. day	0.01	1.37	3.43	3.19	2.05		
Operation							
Postoperative 2. days				4.54	2.86		
Postoperative 4. month				4.53	2.94		
Postoperative 6. month				7.13	4.51		
TSH: Thyroid stimulating hormone, ft ₃ : Free triiodothyronine, ft ₄ : Free thyroxine, WBC: White blood cells, NEU: Neutrophils, TGAb: Thyroglobulin antibodies							

may occur (30-40%) (15). We preferred thyroid surgery because of the recurrence risk after radioactive iodine treatment and her nodules were larger and multiple.

In conclusion, we believe that beside drug-induced agranulocytosis, thyrotoxicosis may induce neutropenia. In this manner; thyrotoxicosis itself may cause leukopenia and thionamides may worsen it. In these cases, permanent treatment should be performed as soon as possible.

Ethics

Informed Consent: Consent form was filled out by all participants, Peer-review: Externally peer-reviewed.

Authorship Contributions

Concept: Ahmet Kaya, Elif Turan, Mustafa Kulaksizoğlu, Bahar Kandemir, İbrahim Erayman, Design: Elif Turan, Data Collection or Processing: Elif Turan, Mustafa Kulaksizoğlu, Analysis or Interpretation: Elif Turan, Literature Search: Elif Turan, Writing: Elif Turan, Ahmet Kaya, Conflict of Interest: No conflict of interest was declared by the authors, Financial Disclosure: The authors declared that this study has received no financial support.

References

- Irvine WJ, Wu FC, Urbaniak SJ, Toolis F. Peripheral blood leucocytes in thyrotoxicosis (Graves' disease) as studied by conventional light microscopy. Clin Exp Immunol 1977;27:216-221.
- Reddy J, Brownlie BE, Heaton DC, Hamer JW, Turner JG. The peripheral blood picture in thyrotoxicosis. N Z Med J. 1981;93:143-145.
- Sprikkelman A, de Wolf JT, Vellenga E. The application of hematopoietic growth factors in drug-induced agranulocytosis: A review of 70 cases. Leukemia 1994;8:2031-2036.
- Hegazi M, Kumar R, Bitar Z, İbrahim E. Pancytopenia related to Graves' disease. Ann Saudi Med 2008;28:48-49.
- Lima CS, Zantut Wittmann DE, Castro V, Tambascia MA, Lorand-Metze I, Saad ST, Costa FF. Pancytopenia in untreated patients with Graves' disease. Thyroid 2006;16:403-409.
- Trotter WR. The relative toxicity of antithyroid drugs. J New Drugs 1962;2:333-343.
- Rosove MH. Agranulocytosis and antithyroid drugs. West J Med 1977;126:339-343.
- Cooper DS. Antithyroid drugs. N Engl J Med 2005;352:905-917.
- Sun MT, Tsai CH, Shih KC. Antithyroid drug-induced agranulocytosis. J Chin Med Assoc 2009;72:438-441.
- Tajiri J, Noguchi S, Murakami T, Murakami N. Antithyroid drug-induced agranulocytosis. The usefulness of routine white blood cell count monitoring. Arch Intern Med 1990;150:621-624.
- Croke AR, Berry JW. Agranulocytosis occurring during methimazole therapy. J Am Med Assoc 1951;145:45-47.
- Shiran A, Shechner C, Dickstein G. Propylthiouracil-induced agranulocytosis in four patients previously treated with the drug. JAMA 1991;266:3129-3130.
- Toth EL, Mant MJ, Shivji S, Ginsberg J. Propylthiouracil-induced agranulocytosis: An unusual presentation and a possible mechanism. Am J Med 1988;85:725-727.
- Cooper DS, Ladenson PW. Thyroid Gland. In: Gardner D, Shoback D, eds. Greenspan's Basic and Clinical Endocrinology, (9th ed). (LANGE Clinical Medicine) McGraw-Hill; 2011.
- DeGroot LJ, Pacini F. Thyroid Nodules. In: De Groot LJ, Beck-Peccoz P, Chrousos G, Dungan K, Grossman A, Hershman JM, Koch C, McLachlan R, New M, Rebar R, Singer F, Vinik A, Weickert MO, editors. Endotext [Internet]. South Dartmouth (MA): MDText.com, Inc; 2012:1-62.